

Before & After Diode Laser Procedures

Quick**White**[™]
Quick**Lase**[™]

Haemostasis



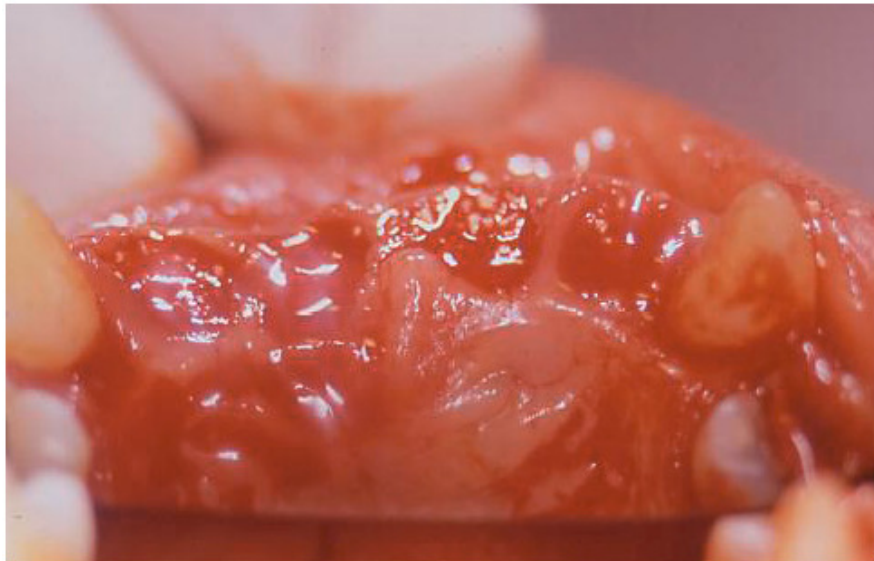

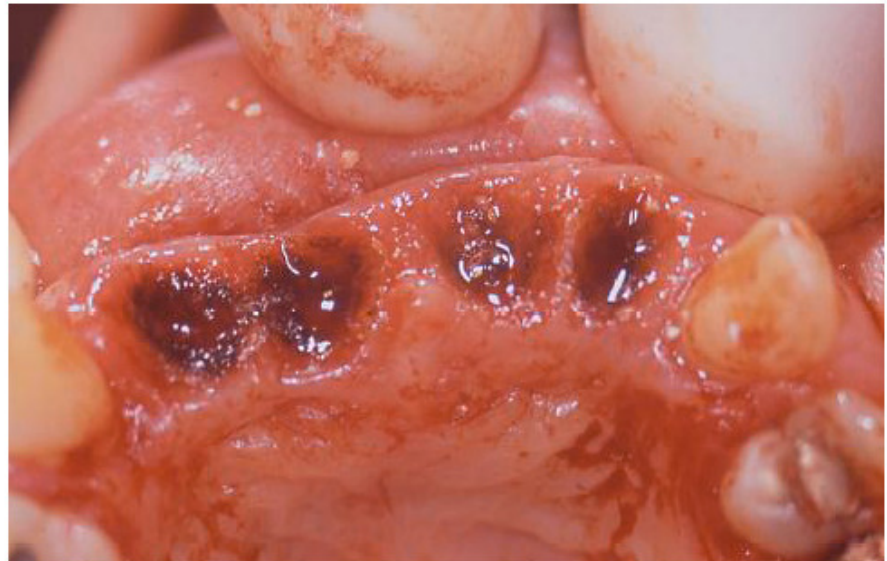

Altered Passive Eruption



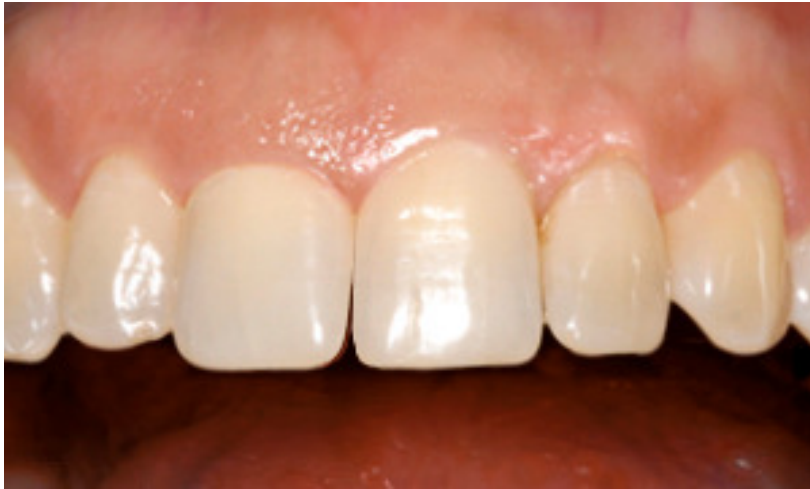

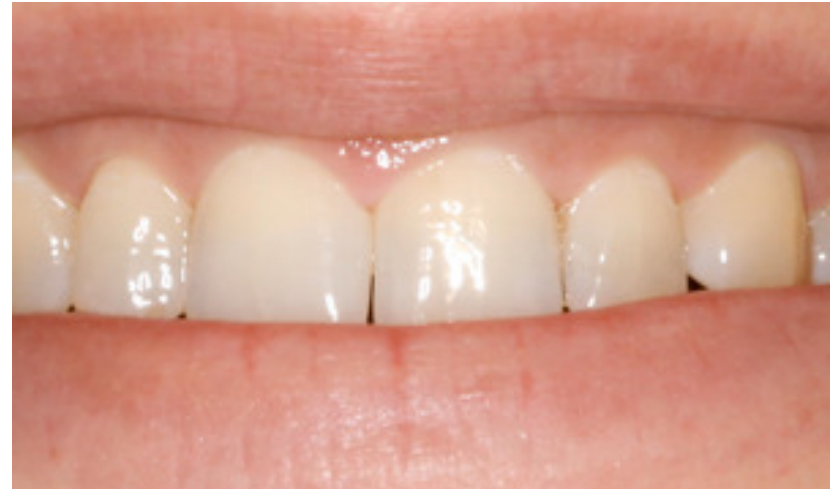

Gingival hyperplasia



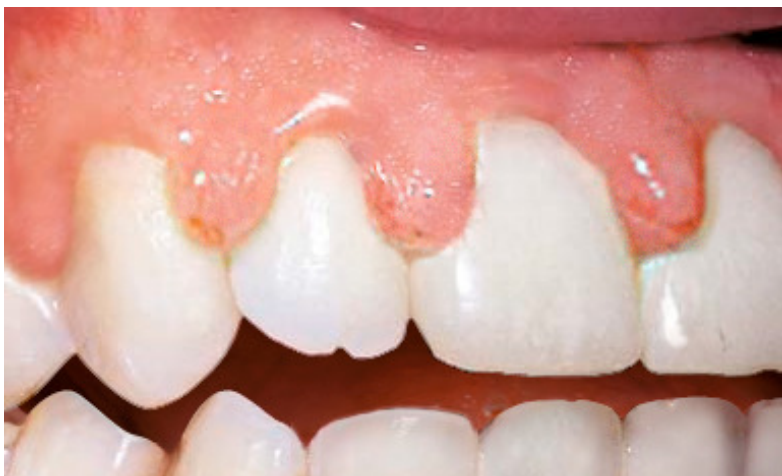

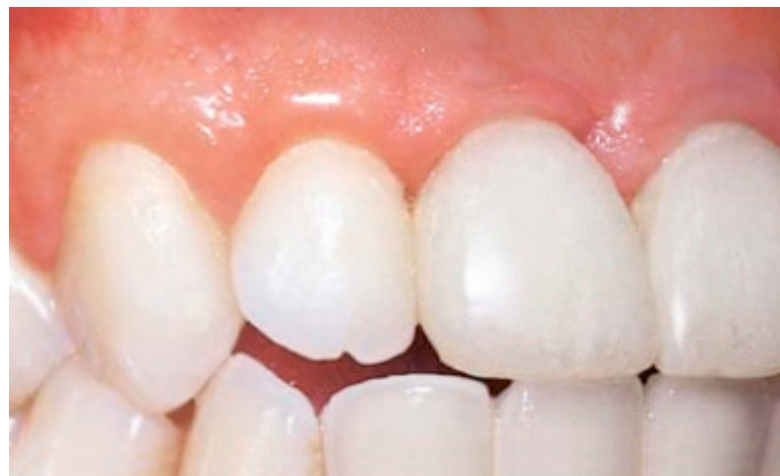

Impression Troughing



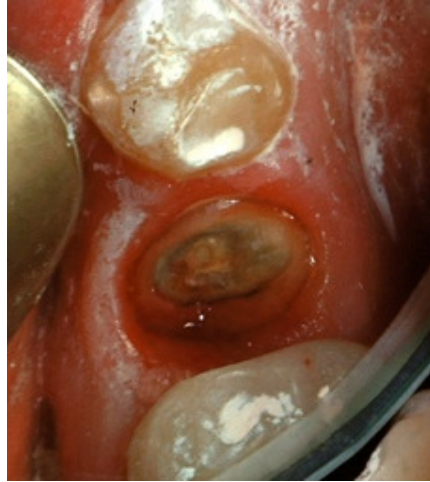

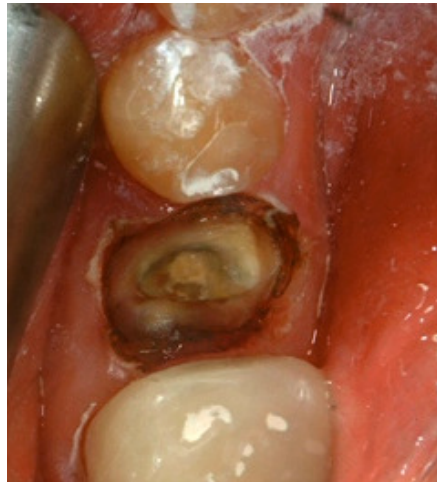

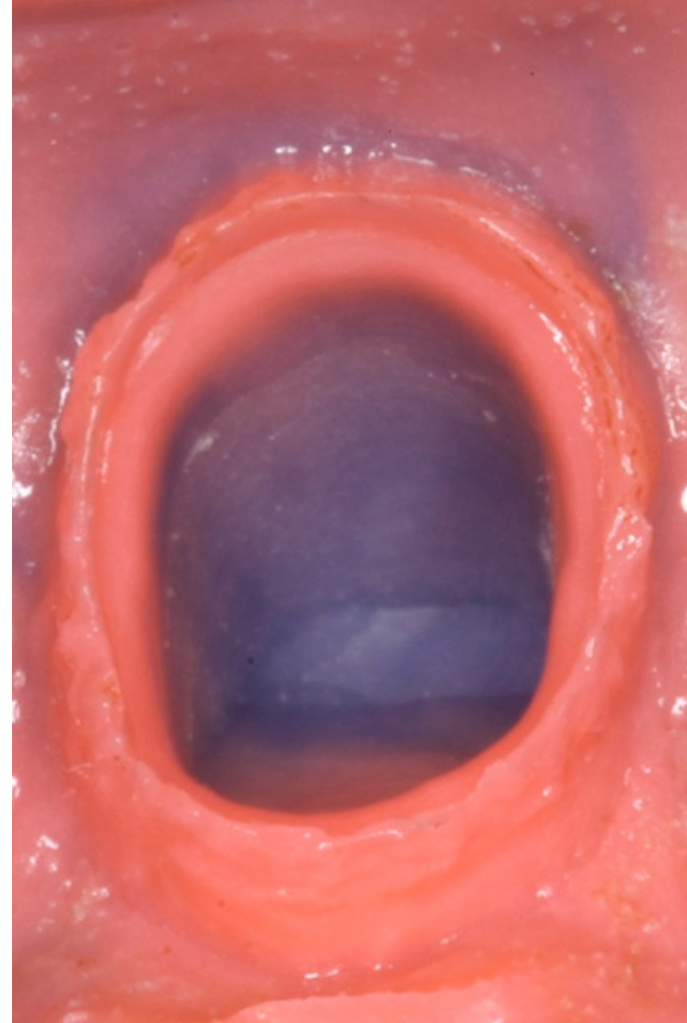

Gingivectomy

**Removal of hyperplastic gum tissue that has grown into cavity
Gingival recontouring prior to aesthetic work**



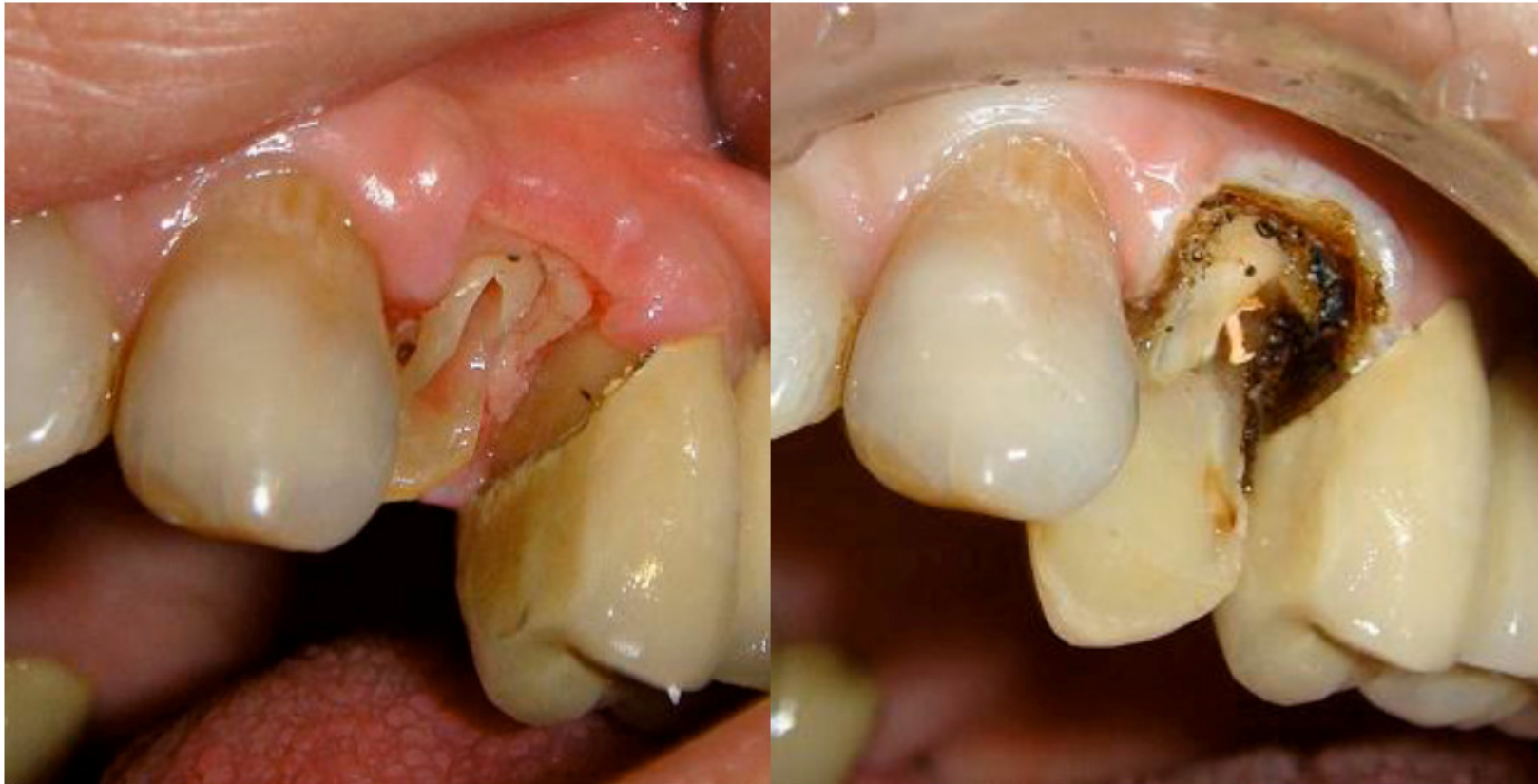

Fibrous Tissue Removal



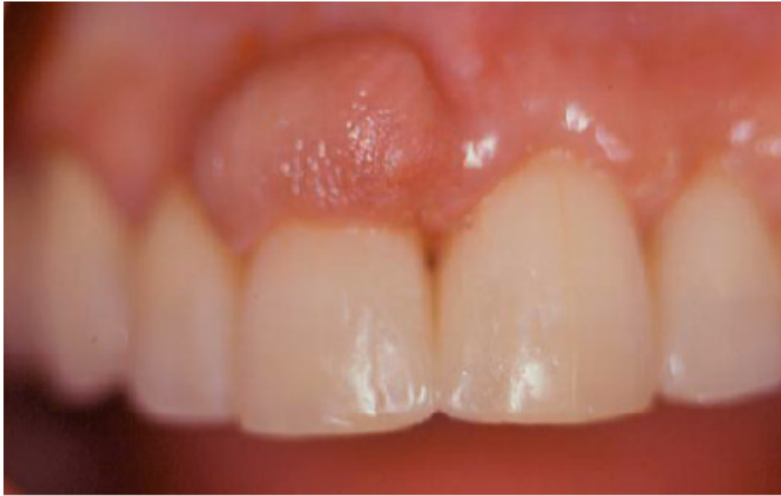

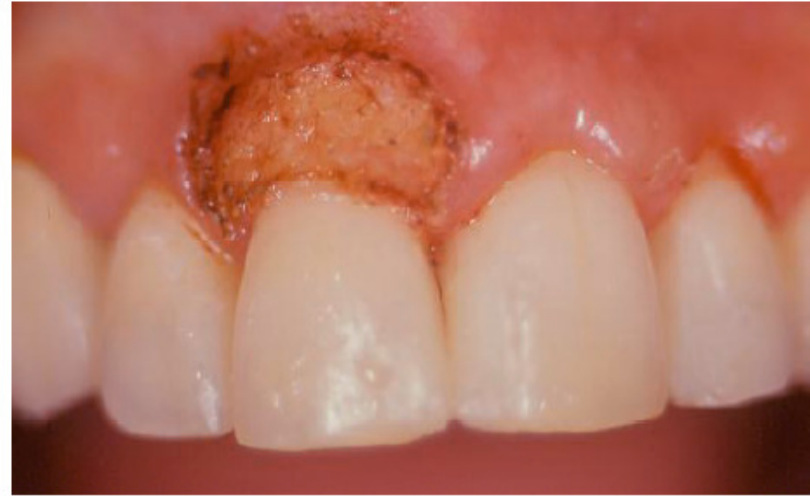

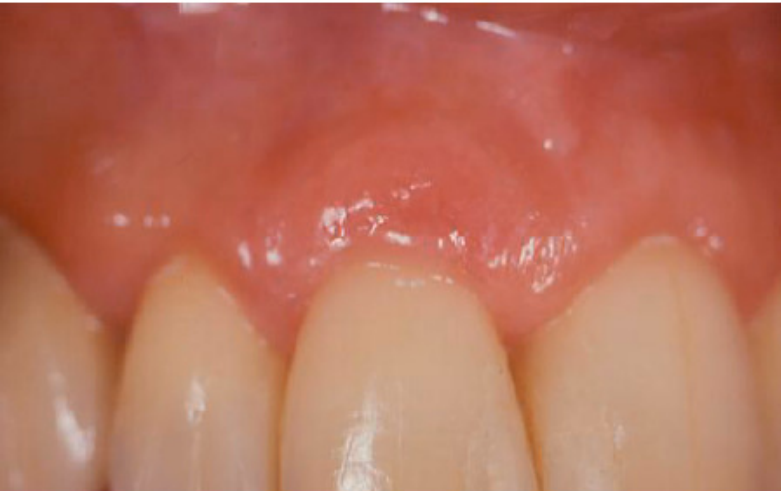

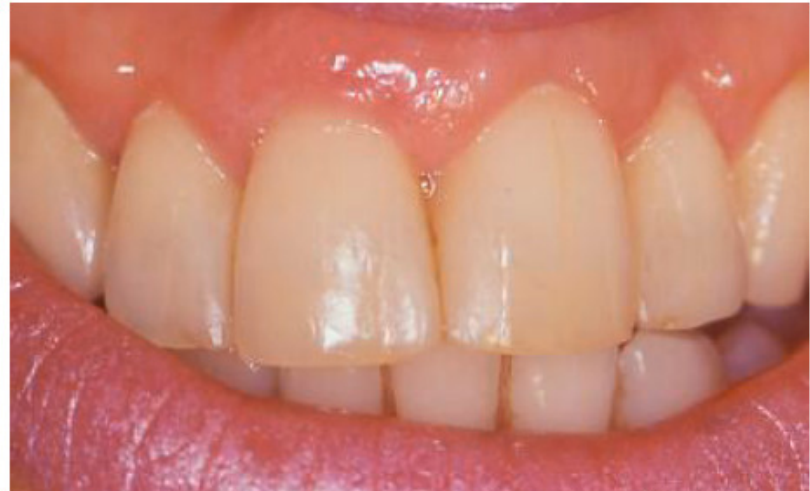

Operculectomy



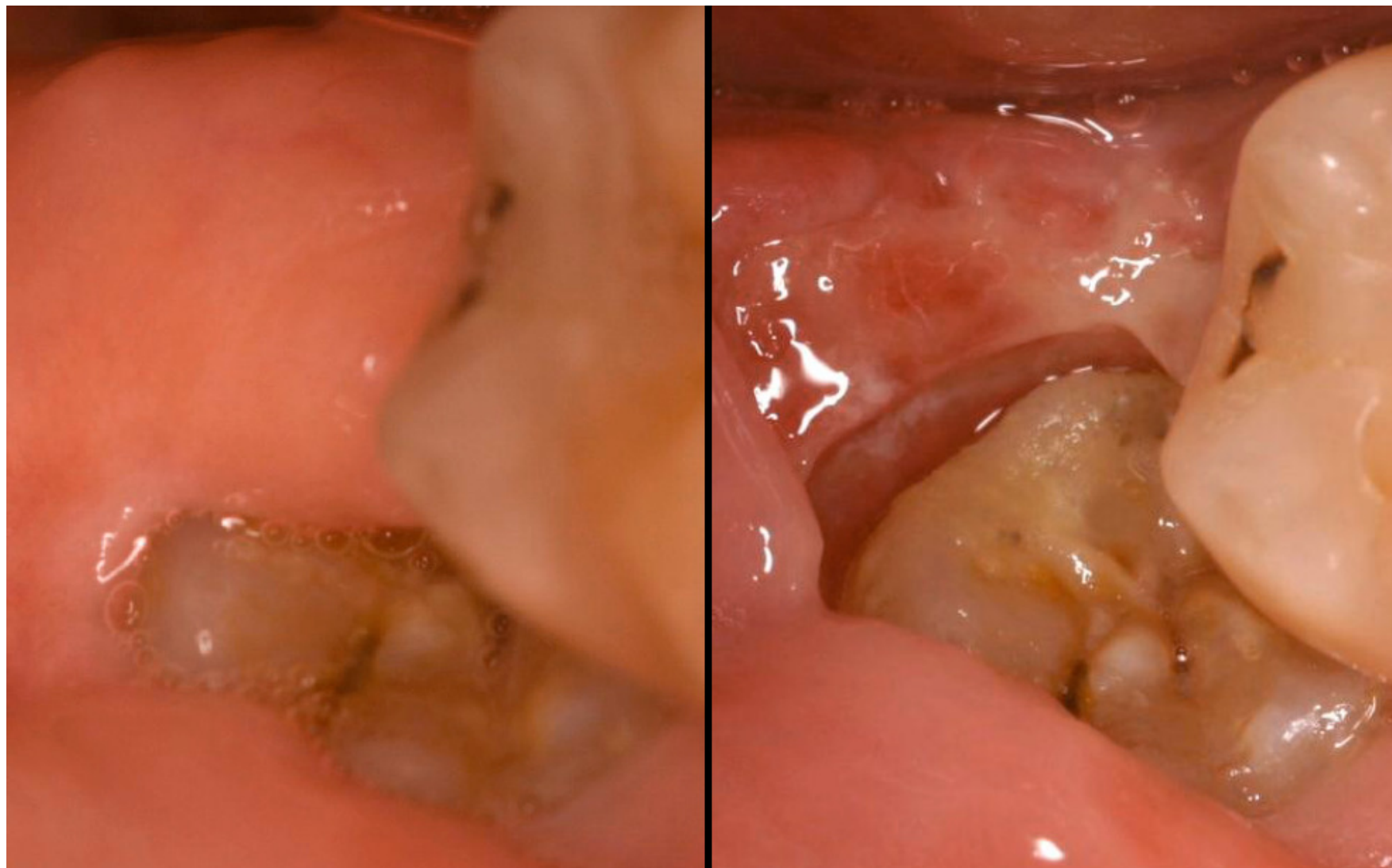

Laser Whitening



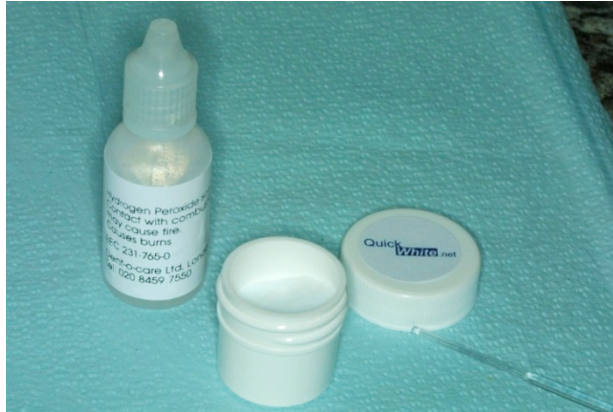

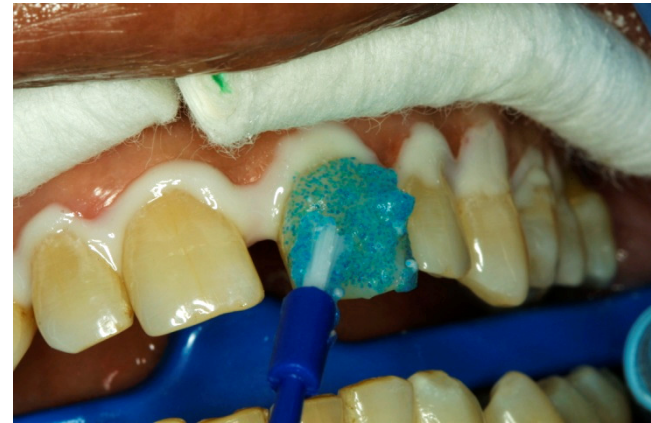

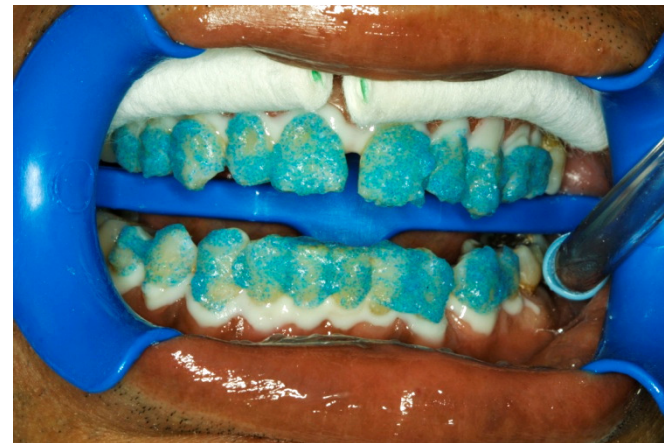

Laser Whitening/Bleaching



QuickWhite™
QuickLase™

Periodontics

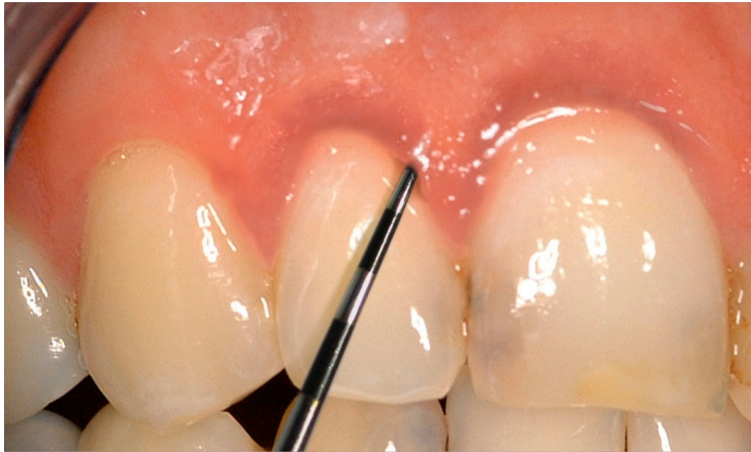

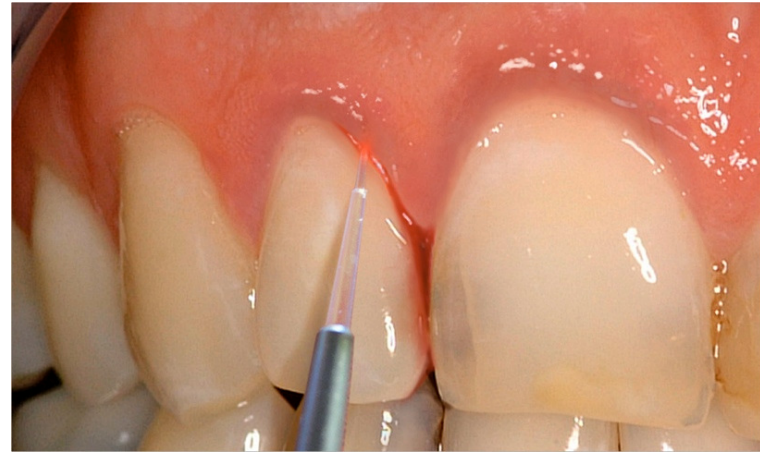

QuickWhite™
QuickLase™

Frenectomy



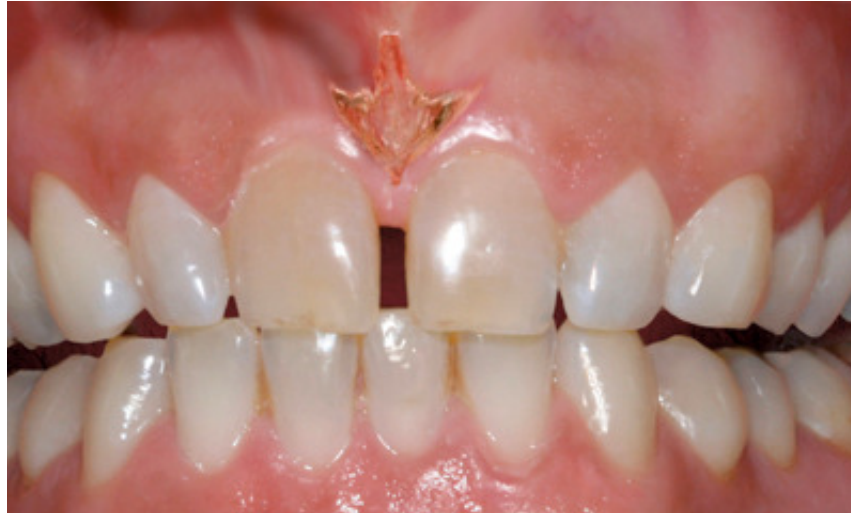

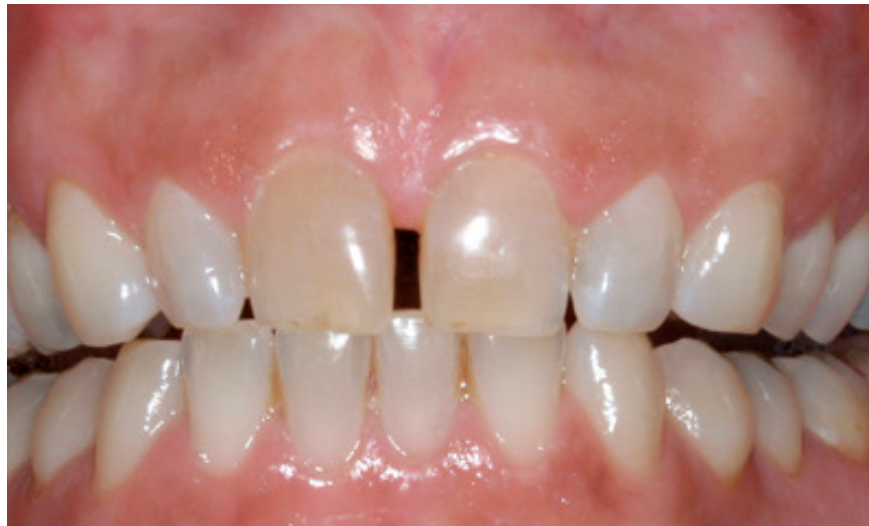

Second Stage Implant Surgery



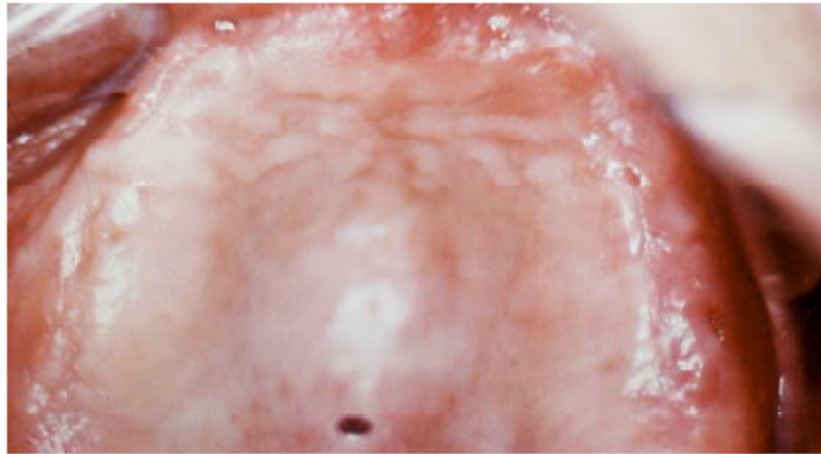

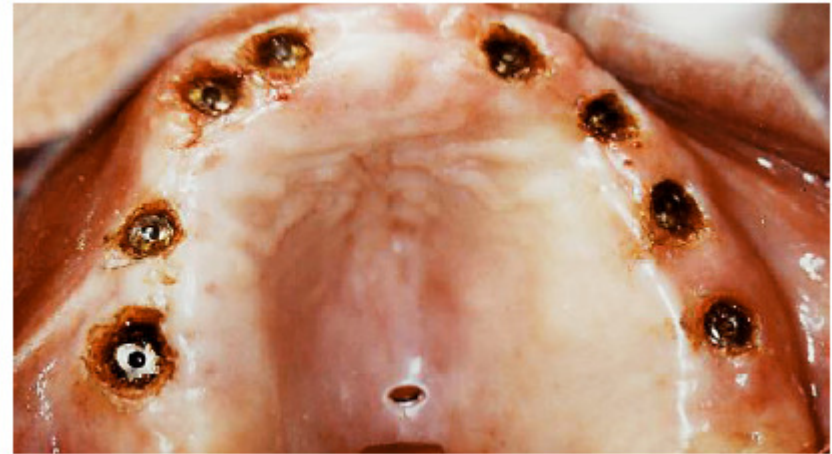

Second Stage Implant Surgery



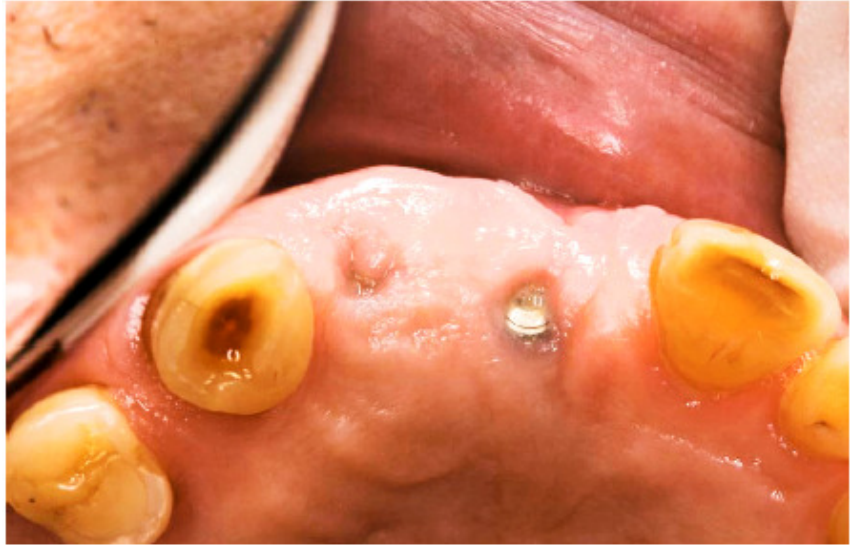

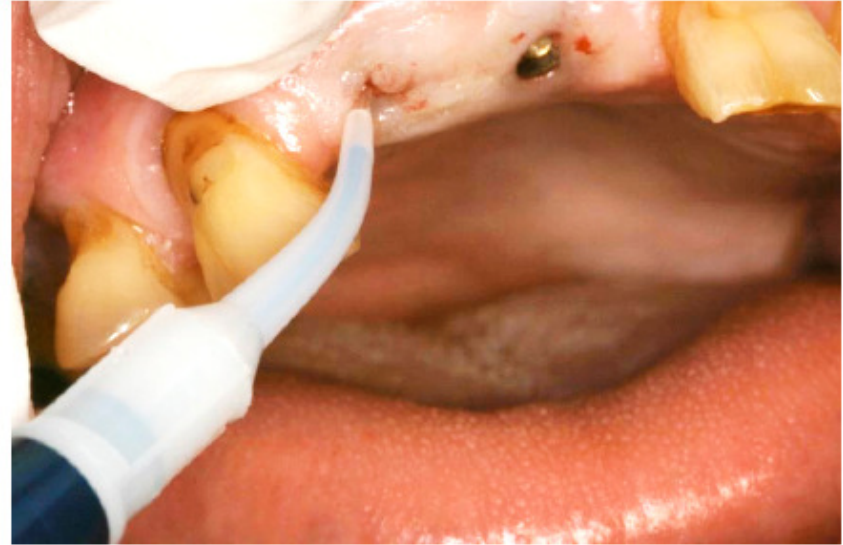

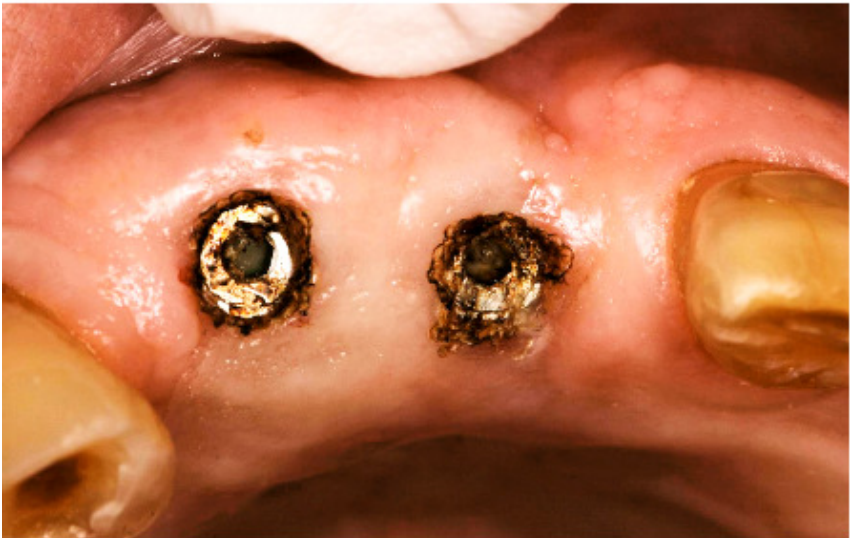

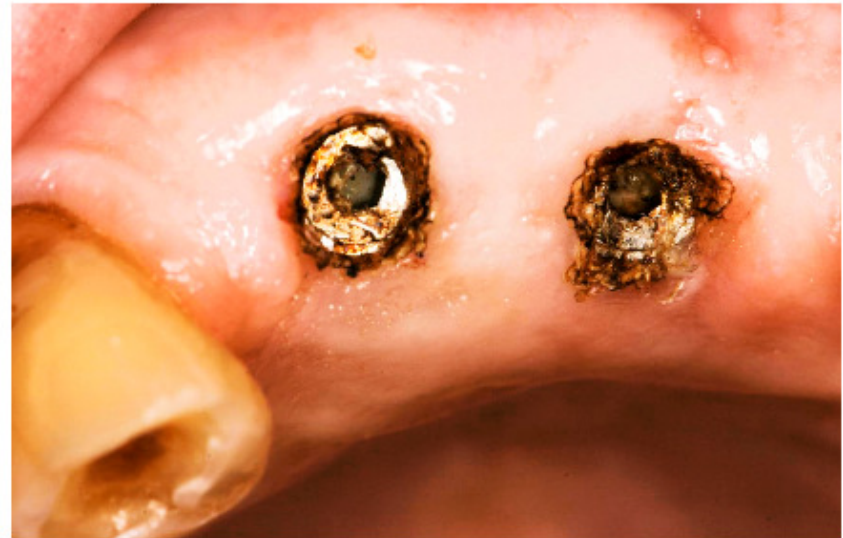

Peri-implantitis Mucositis



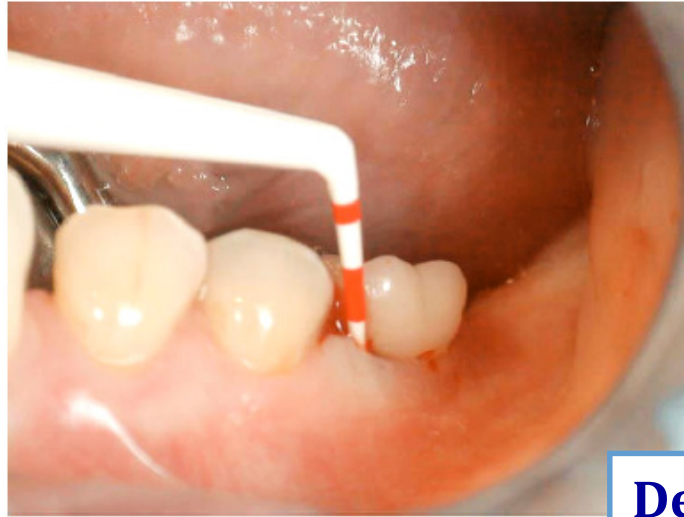

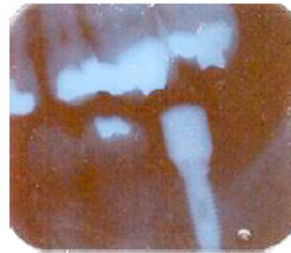

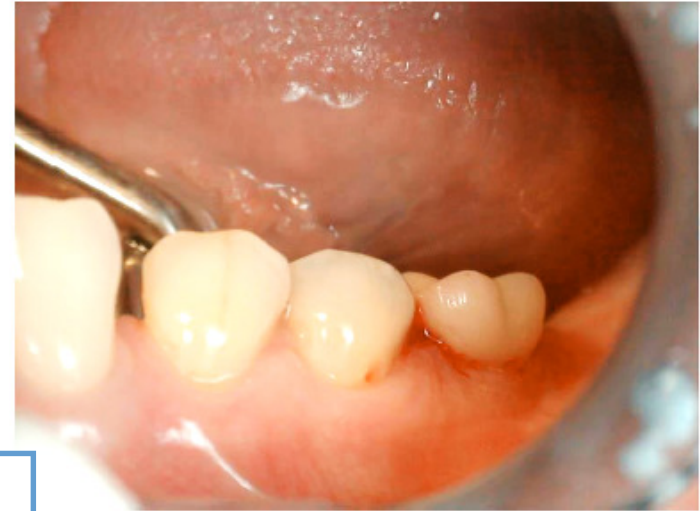

Decontamination

- Contact
- Non initiated fiber
- Pulsed mode



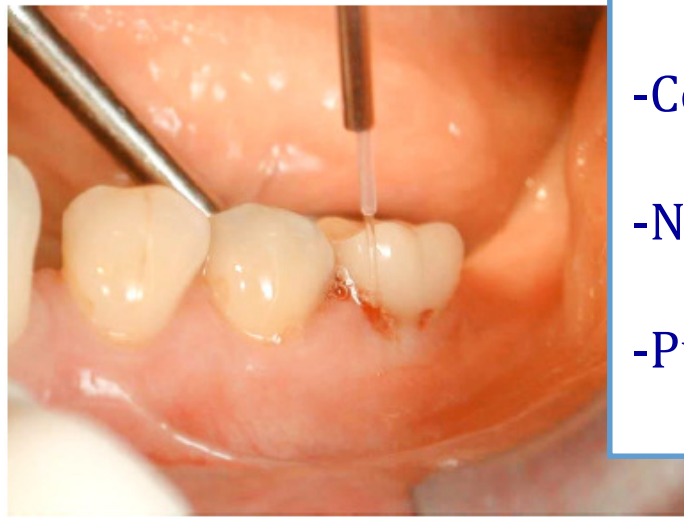

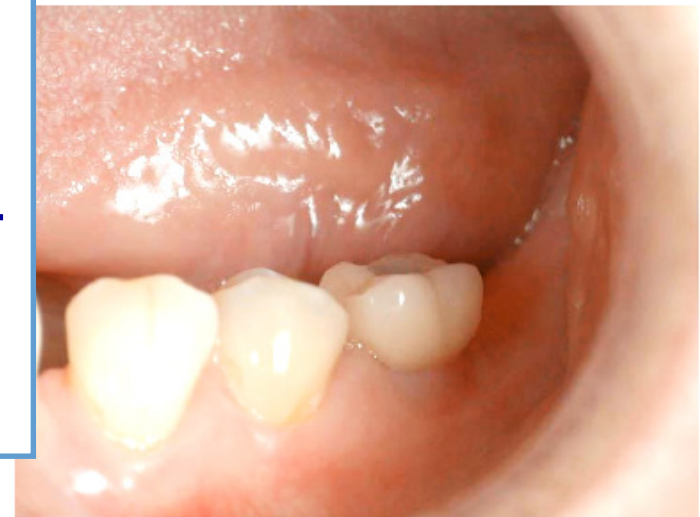

Peri-implantitis



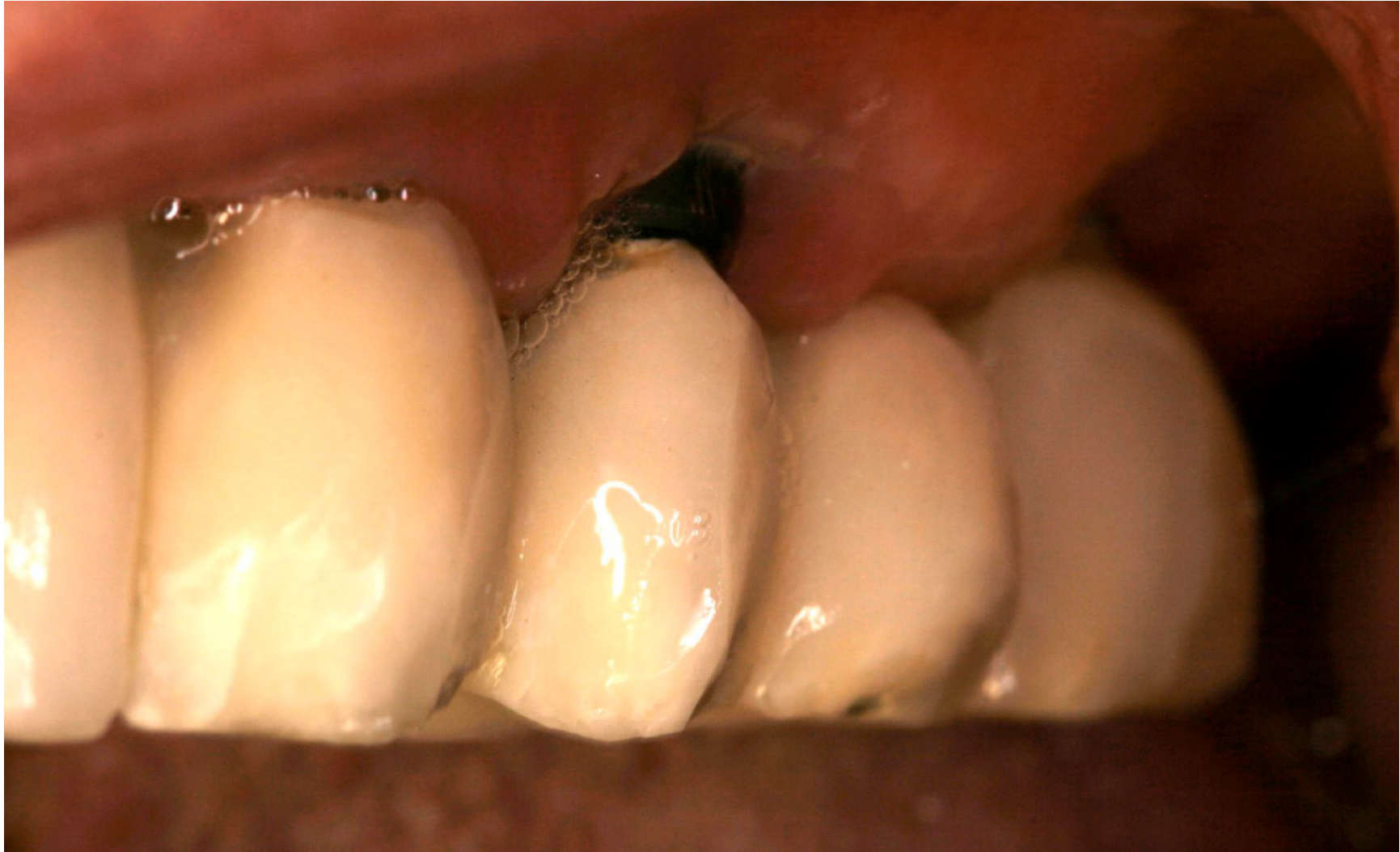

Peri-implantitis



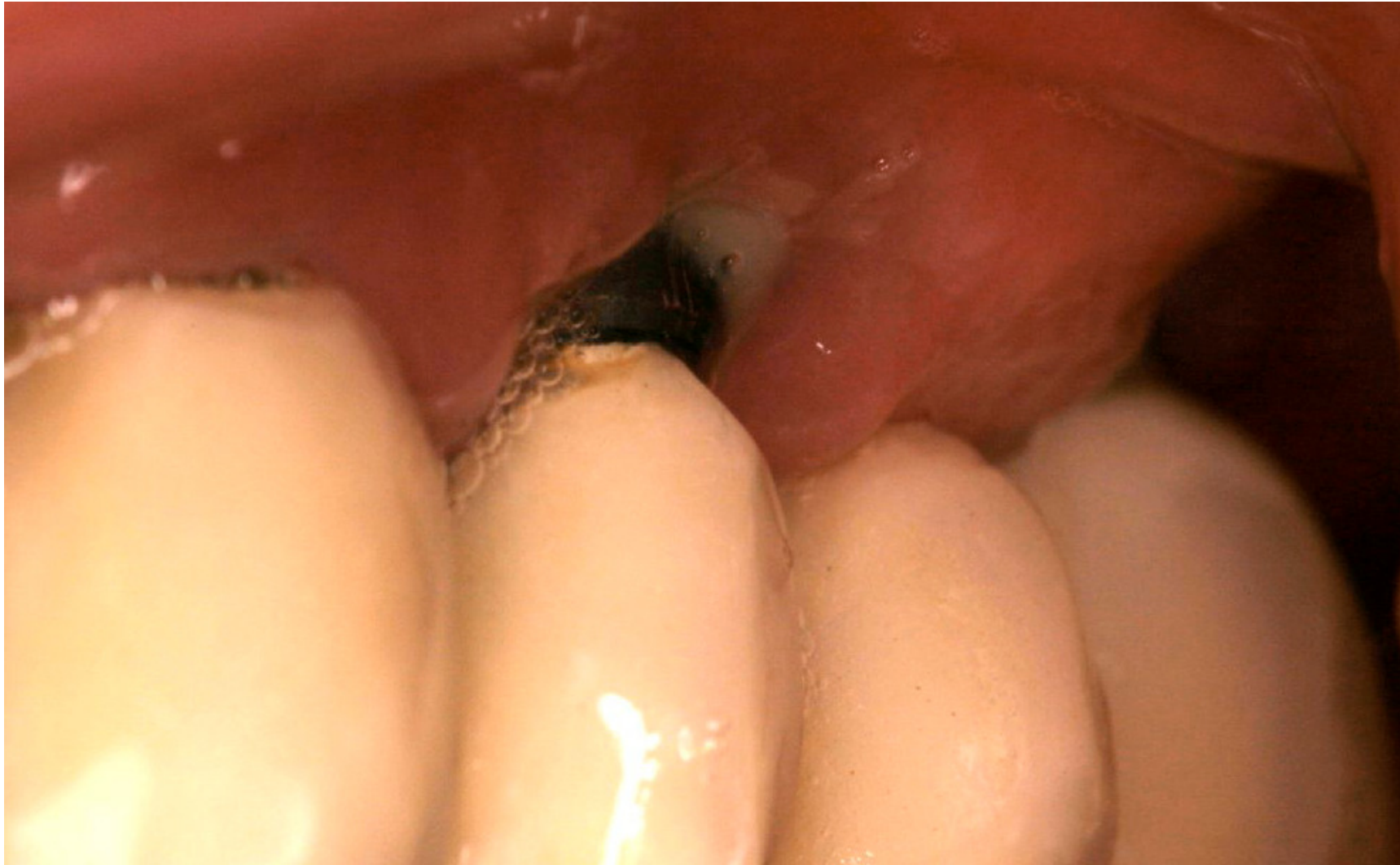

Peri-implantitis



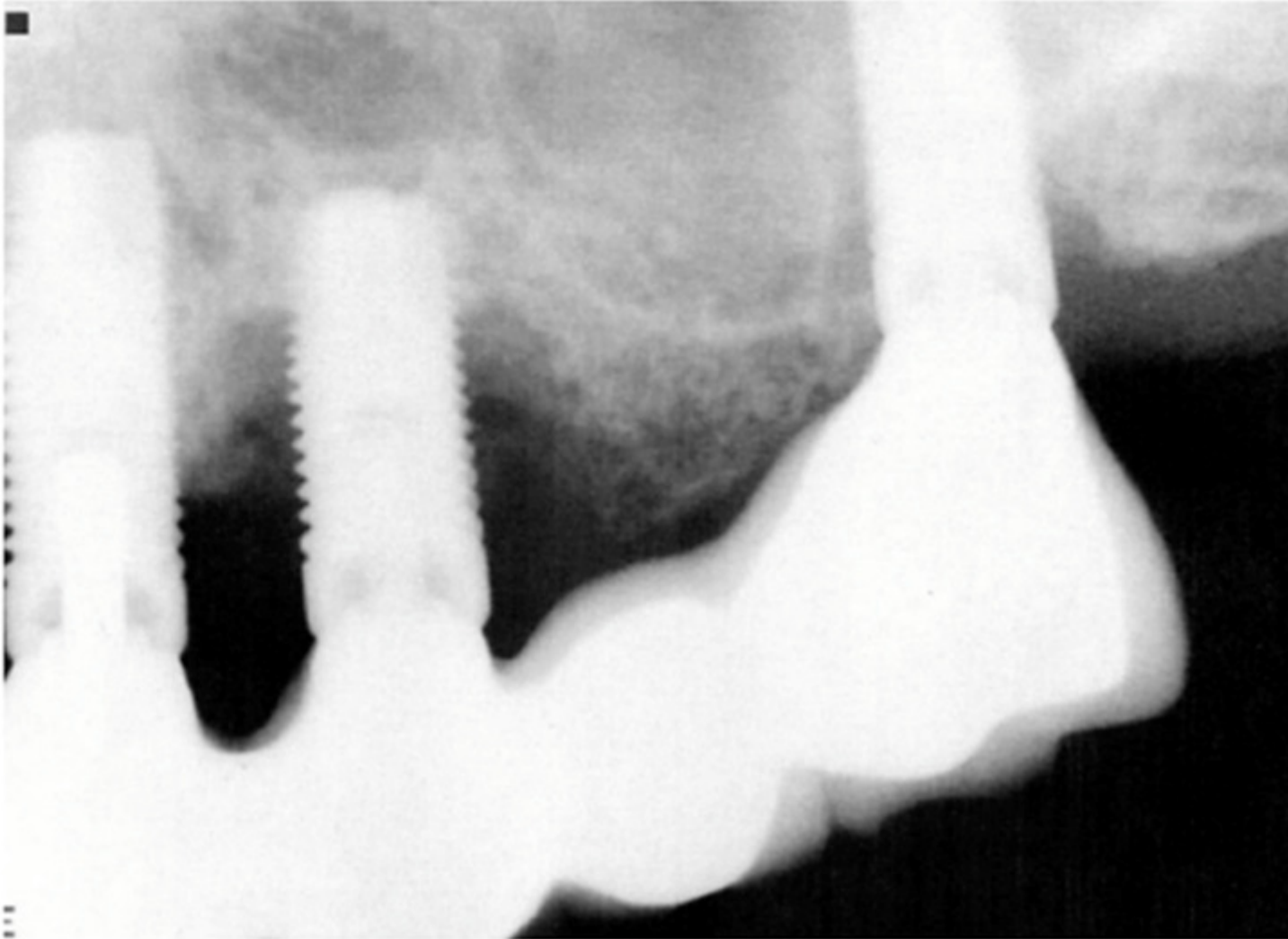

Peri-implantitis



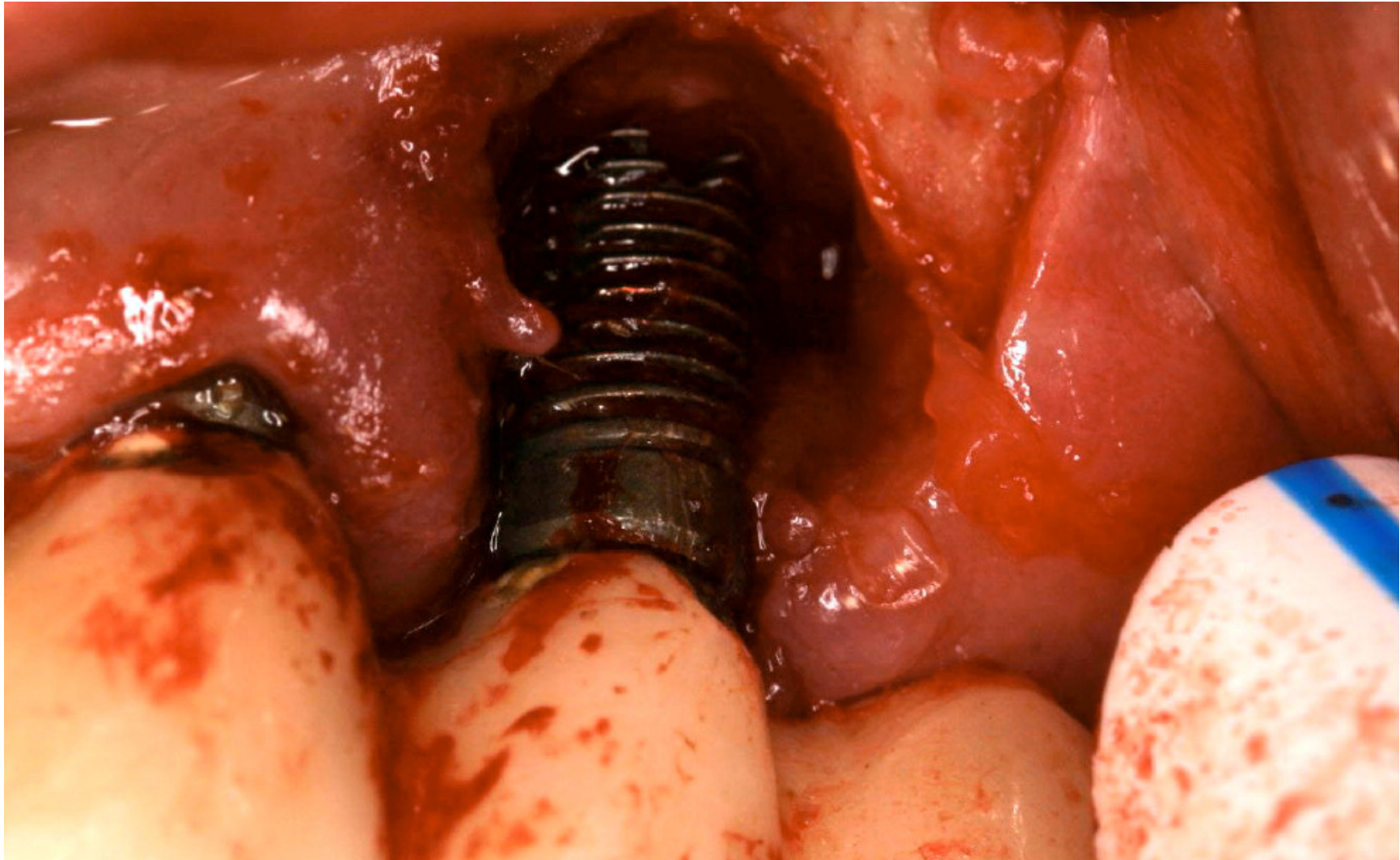

Peri-implantitis



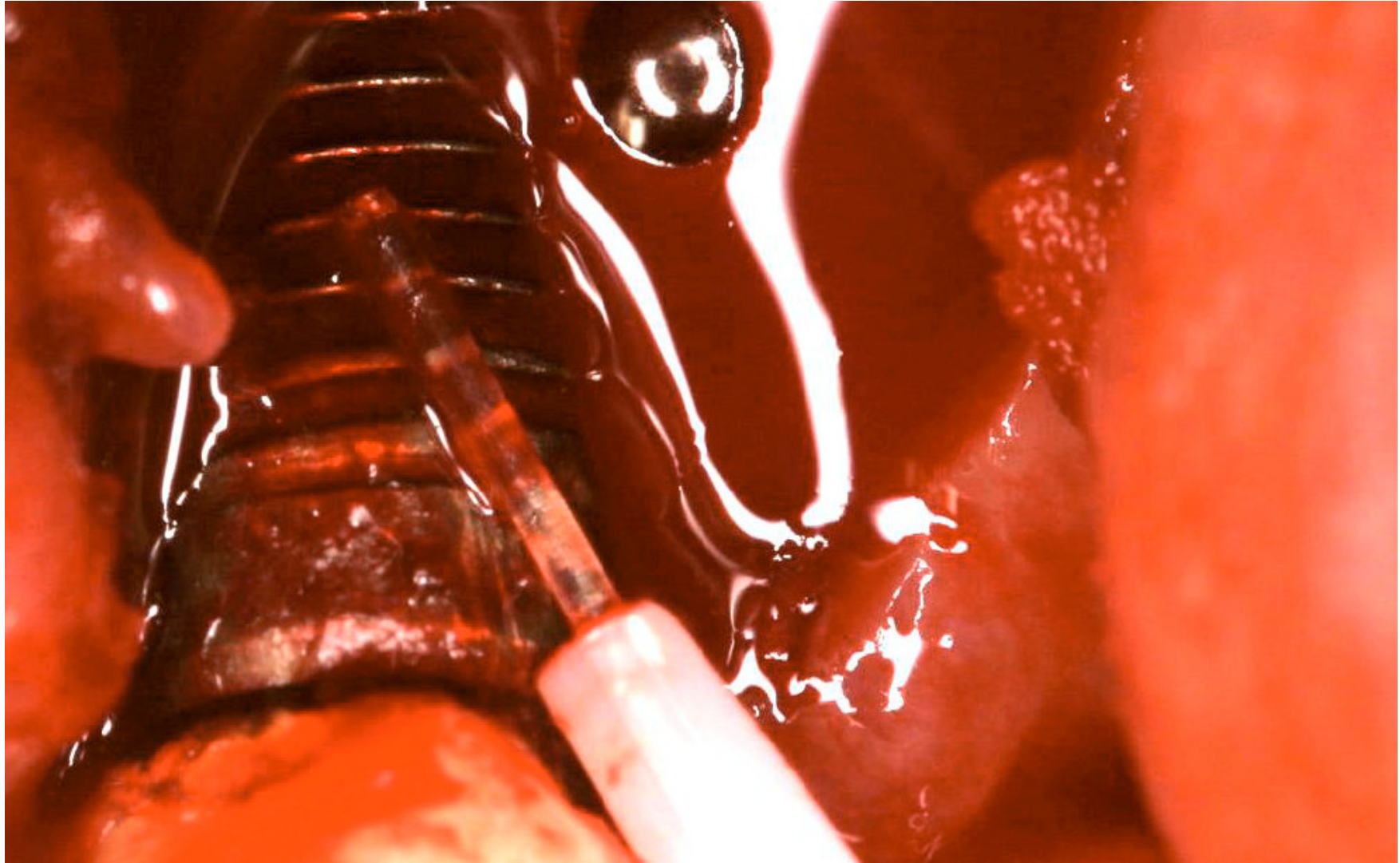

Post Ortho Laser Uses

GINGIVECTOMY

BEFORE



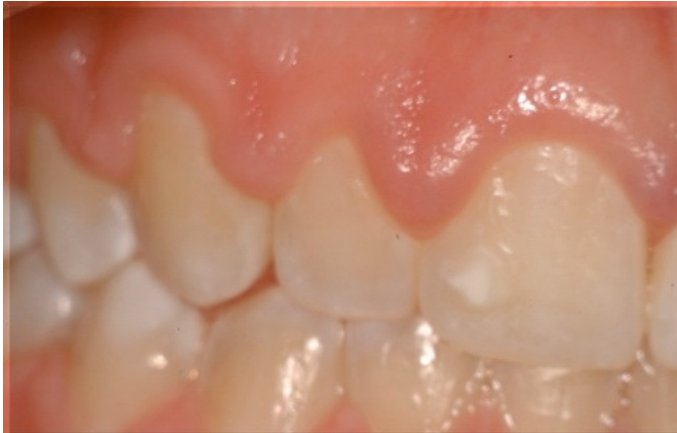

AFTER



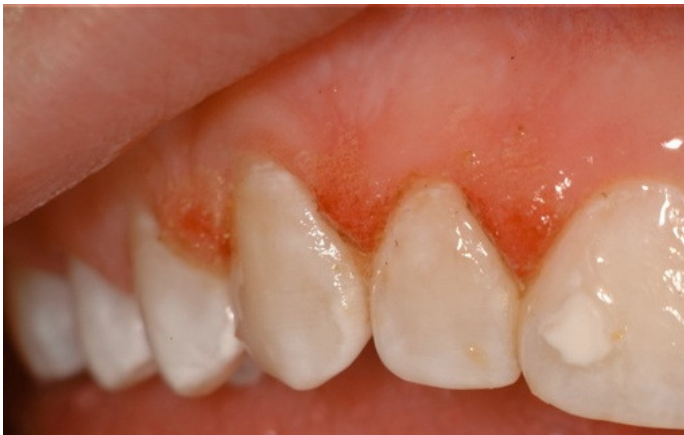

PAPILLARY RESHAPING

BEFORE



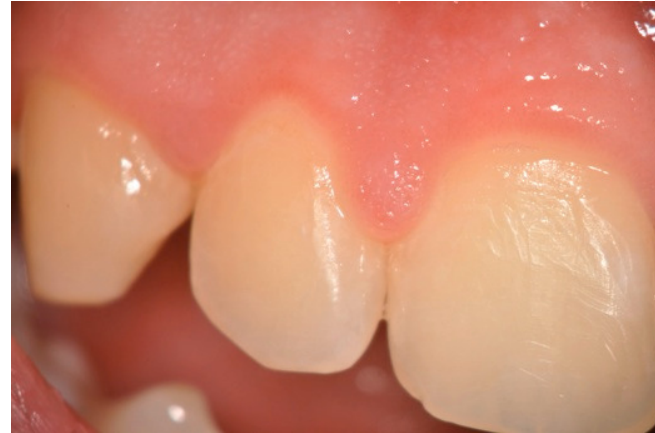

AFTER



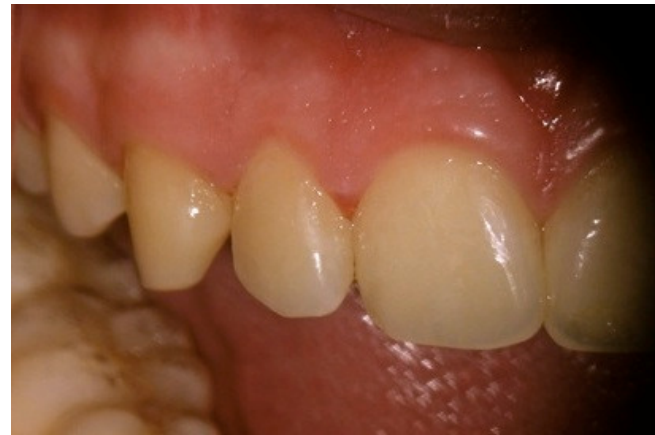

Pre Ortho Laser Uses

FRENECTOMY

BEFORE



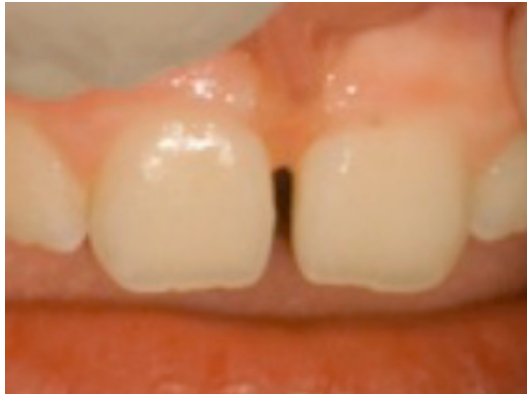

AFTER



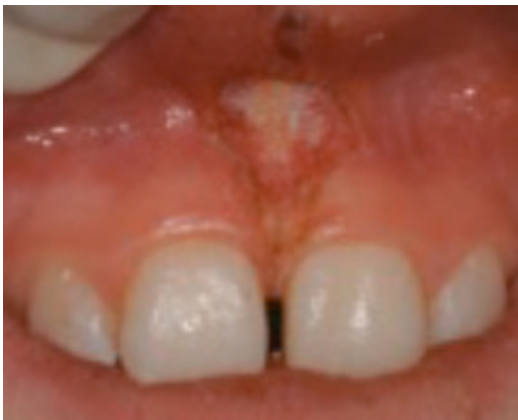

OPERCULECTOMY

BEFORE



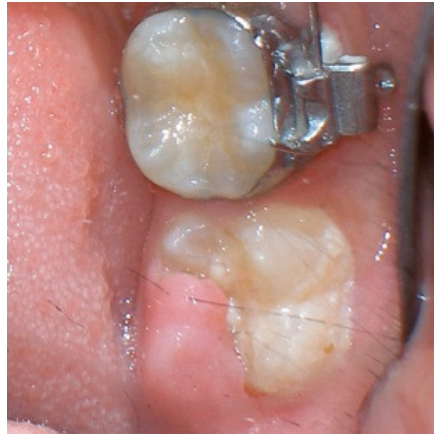

AFTER



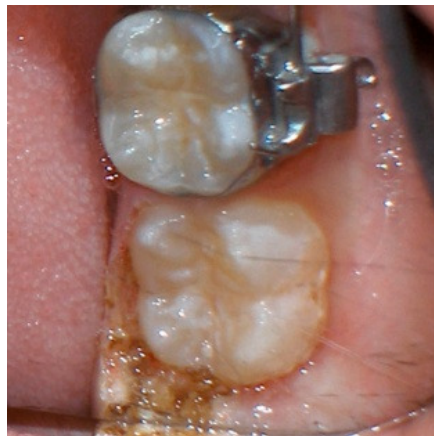

TOOTH EXPOSURE BRACKET PLACEMENT

BEFORE



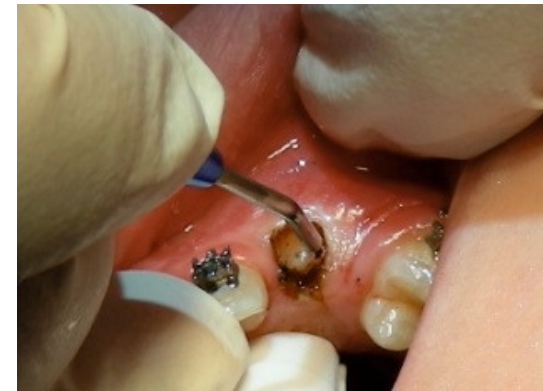

AFTER



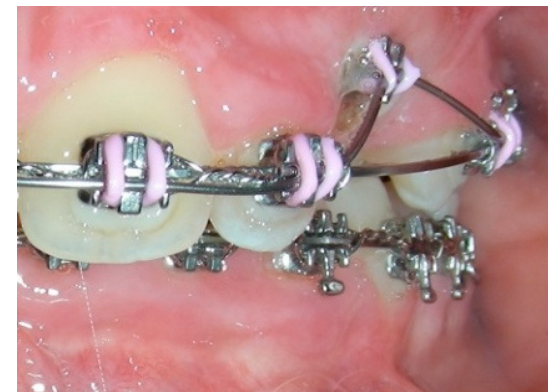

Vestibuloplasty

Upper Jaw



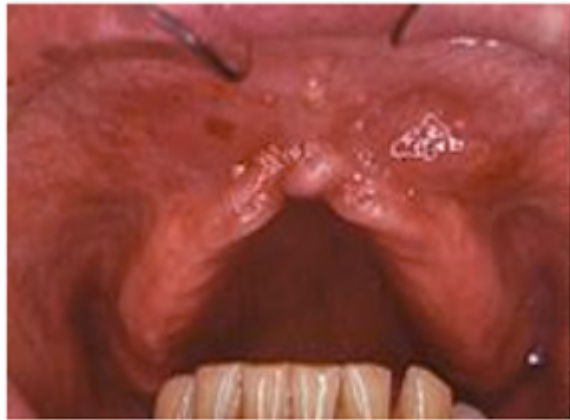

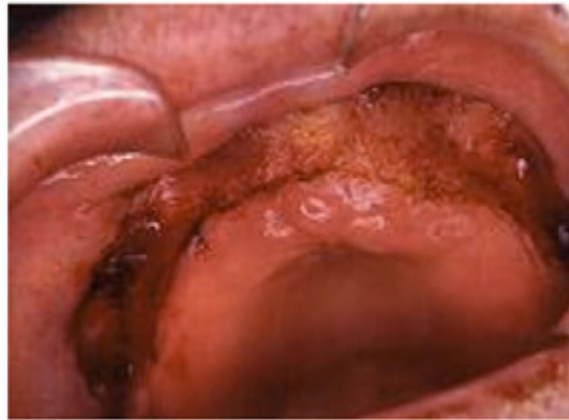

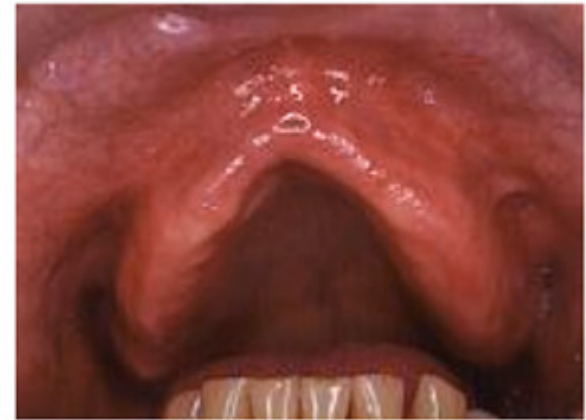

Abscess Incision



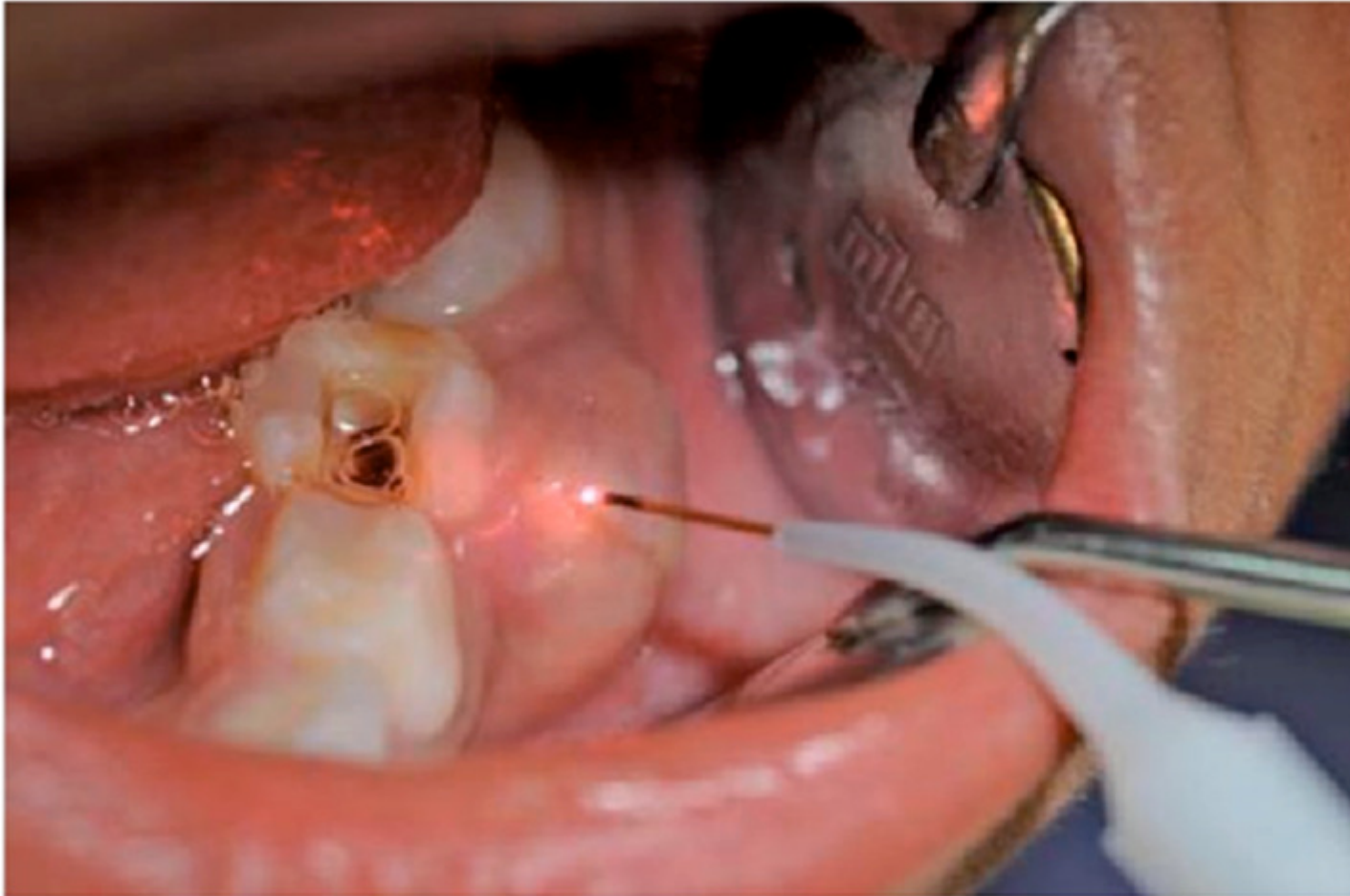

Laser incision at acute, submucous abscess in primary dentition

QuickWhite™
QuickLase™

Gingival Pigmentation



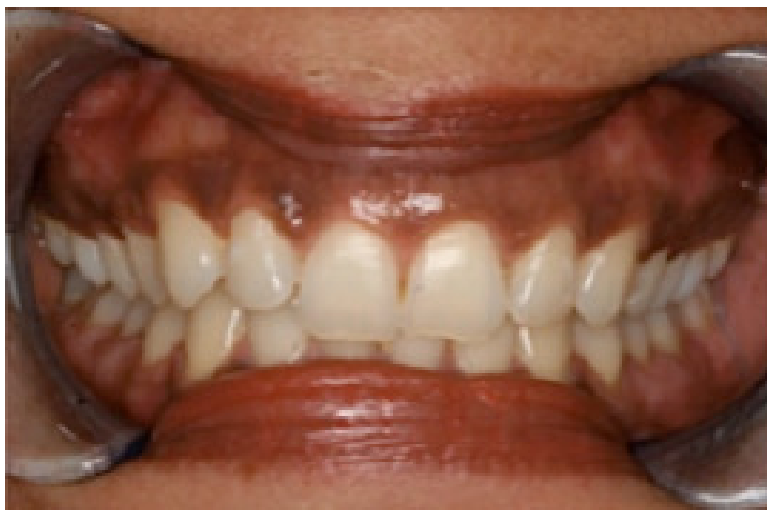

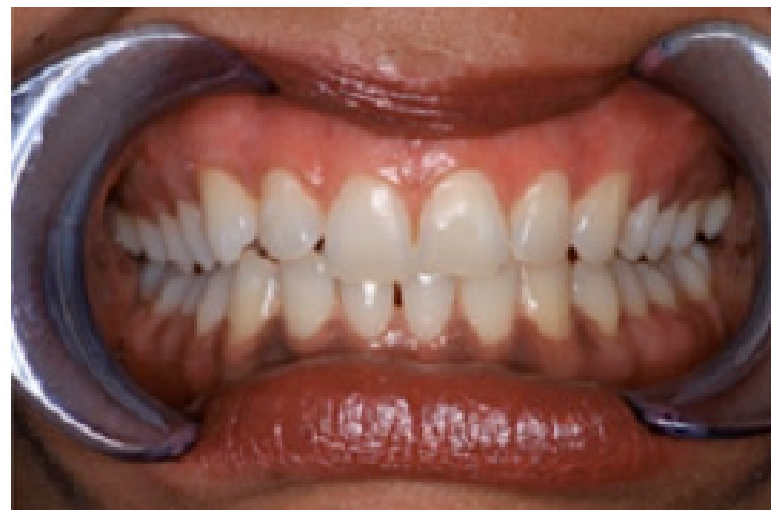

QuickWhite™
QuickLase™